# Seborrheic Keratosis or Poroma?



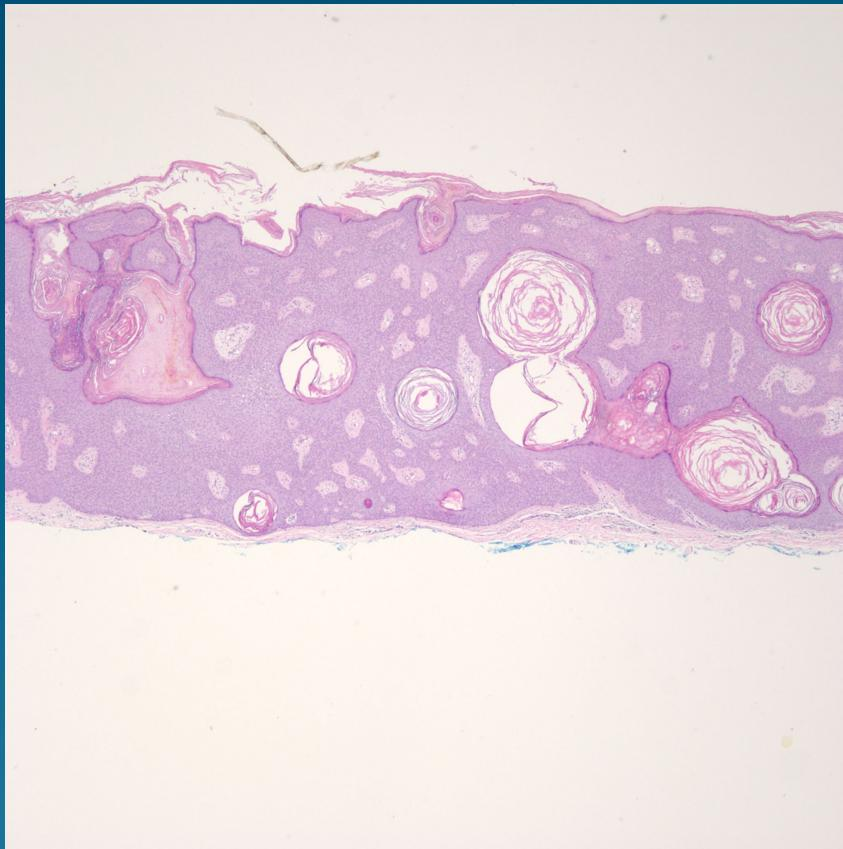

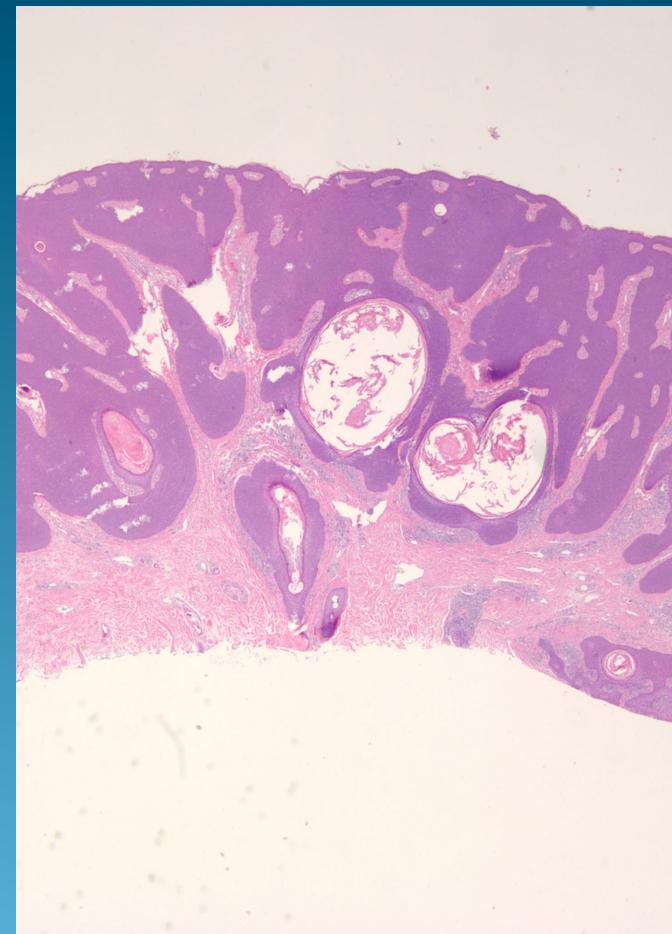

## Seborrheic Keratosis



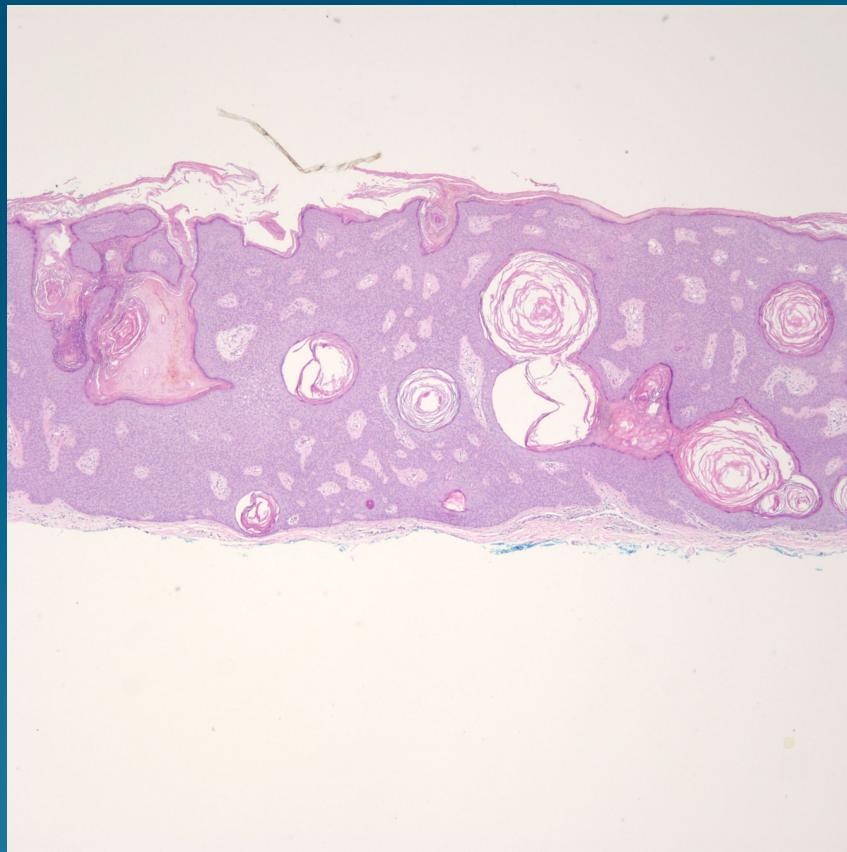

## Poroma



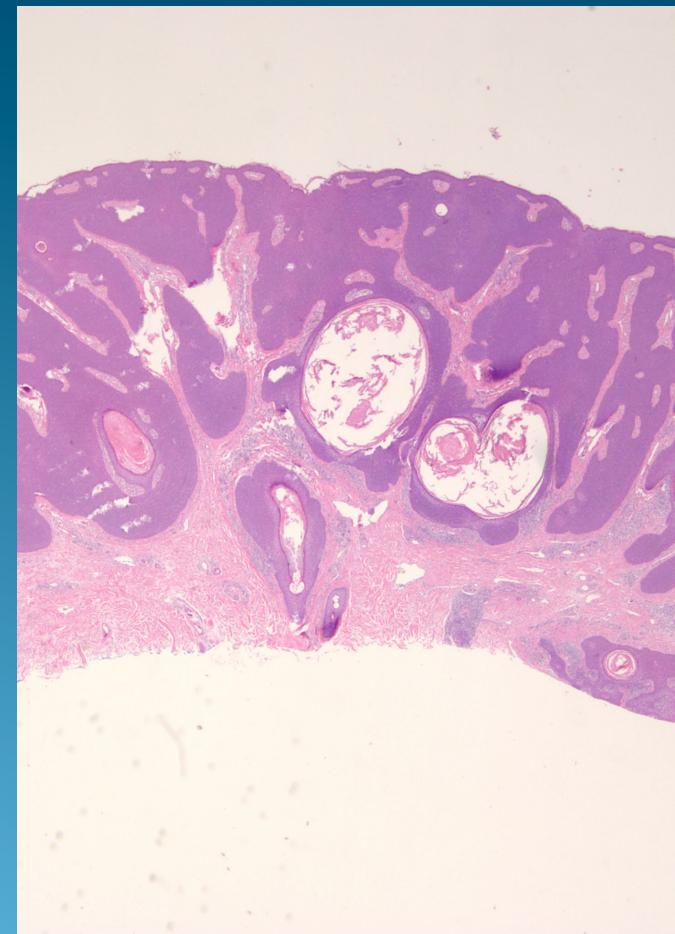

## Seborrheic Keratosis

- Flat basal epithelial layer
- Horn pseudocysts
- Minimal cytologic atypia
- No hyalinized vessels
- No ductal differentiation

## Poroma

- Rounded pushing basal epithelial layer
- Horn pseudocysts
- Minimal cytological atypia
- Hyalinized vessels
- Focal ductal differentiation